

X-RAY ASSOCIATES

REVISED: APRIL 2017

Id Label

NOT A REPORT!

SONOGRAPHER'S COMMENTS ONLY

CLINICAL HX.

PREV U/S: ☐ YES ☐ NO

RIGHT BLOOD PRESSURE:

DOMINANT HAND	RIGHT	LEFT
------------------	-------	------

LEFT BLOOD PRESSURE:

<u>RIGHT SITE</u>	YES	NO
ARTERIAL STENOSIS		
ARTERIAL CALCIFICATION		

<u>LEFT SITE</u>	YES	NO
ARTERIAL STENOSIS		
ARTERIAL CALCIFICATION		

<u>RIGHT SITE</u>	PSV	WAVE	PLAQUE
SUBCLAVIAN A - ABOVE CLAVICLE			
SUBCLAVIAN A - BELOW CLAVICLE			
AXILLARY A			
BRACHIAL A			
RADIAL A			
ULNAR A			



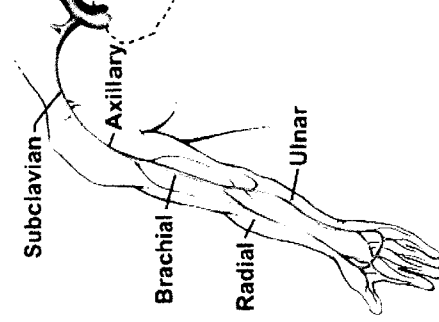

<u>LEFT SITE</u>	PSV	WAVE	PLAQUE
SUBCLAVIAN A - ABOVE CLAVICLE			
SUBCLAVIAN A - BELOW CLAVICLE			
AXILLARY A			
BRACHIAL A			
RADIAL A			
ULNAR A			

<u>RIGHT</u>	DIAMETER	CALCIFICATION
BRACHIAL ARTERY SIZE	PROX	
	MID	
	DIST	
RADIAL ARTERY SIZE	PROX	
	MID	
	DIST	

<u>LEFT</u>	DIAMETER	CALCIFICATION
BRACHIAL ARTERY SIZE	PROX	
	MID	
	DIST	
RADIAL ARTERY SIZE	PROX	
	MID	
	DIST	

DISTANCE OF BRACHIAL A FROM ANTECUBITAL FOSSA _____

PALMER ARTERY PATENT YES _____ NO _____

DISTANCE OF BRACHIAL FROM ANTECUBITAL FOSSA _____

PALMER A RTERY PATENT YES _____ NO _____

*5 4 3 2 1